

CLOVES syndrome in a six-month-old infant: The importance of cutaneous findings

Síndrome de CLOVES em lactente de 6 meses: a importância das manifestações cutâneas

Francisca Alves^{1,a,*}, Francisca Morgado¹, Sérgio Sousa², and Leonor Ramos¹

¹Dermatology Department; ²Genetics Department, Coimbra Hospital and University Center, Coimbra, Portugal

^aORCID: 0000-0002-9234-6070

Abstract

CLOVES syndrome is a rare overgrowth syndrome caused by an activating somatic mutation in the *PIK3CA* gene. We report the case of a six-month-old male that presented with a complex dermatosis with evolution since birth. Physical examination revealed a reticulated erythematous patch that affected the right anterior chest wall, where it showed sharp demarcation at the midline. He also had gigantism of the hands and feet, with an acral furrowing of the skin. Later on, he developed papillomatous plaque lesions in the cervical region, suggestive of epidermal nevi. Genetic study performed on lesional skin confirmed the *PIK3CA* mutation, establishing the diagnosis of CLOVES syndrome. The present case stands out given the rarity of this entity. Early differentiation between other overgrowth syndromes is important, namely because of the worse prognosis of Proteus. Moreover, we emphasize the importance of cutaneous findings and the dermatologist's role in the diagnostic approach to such cases.

Keywords: CLOVES. Overgrowth syndrome. Paediatric dermatology.

Resumo

O síndrome de CLOVES é um síndrome de hipercrecimento raro, causada por uma mutação somática ativadora no gene *PIK3CA*. Relatamos o caso de um menino de seis meses, que se apresentou com uma dermatose complexa, de evolução congénita. O exame físico revelou uma mancha eritematosa reticulada ocupando a parede torácica anterior à direita, onde apresentava demarcação muito bem delimitada na linha média. Apresentava ainda gigantismo nas mãos e nos pés, com aspecto "furrowed" acral. Posteriormente, desenvolveu lesões em placa papilomatosas na região cervical, sugestivas de nevo epidérmico. O estudo genético realizado na pele lesional confirmou a mutação *PIK3CA*, estabelecendo o diagnóstico de síndrome CLOVES. O presente caso destaca-se pela raridade desta entidade. A diferenciação precoce com outros síndromes de hipercrecimento é importante, principalmente por causa do pior prognóstico de Proteus. Além disso, realçamos a importância dos achados cutâneos e do papel do dermatologista na abordagem diagnóstica inicial destes casos.

Palavras-chave: CLOVES. Síndrome de sobrecrescimento. Dermatologia pediátrica.

Corresponding author:

*Francisca Alves

E-mail: francisca.alves37@gmail.com

2797-5001 / © 2022 Portuguese Society of Dermatology and Venereology. Published by Permanyer. This is an open access article under the CC BY-NC-ND license (<http://creativecommons.org/licenses/by-nc-nd/4.0/>).

Received: 25-10-2021

Accepted: 10-02-2022

DOI: 10.24875/PJDV.M22000029

Available online: 02-08-2022

Port J Dermatol and Venereol. 2022;80(2):138-141

www.portuguesejournalofdermatology.com



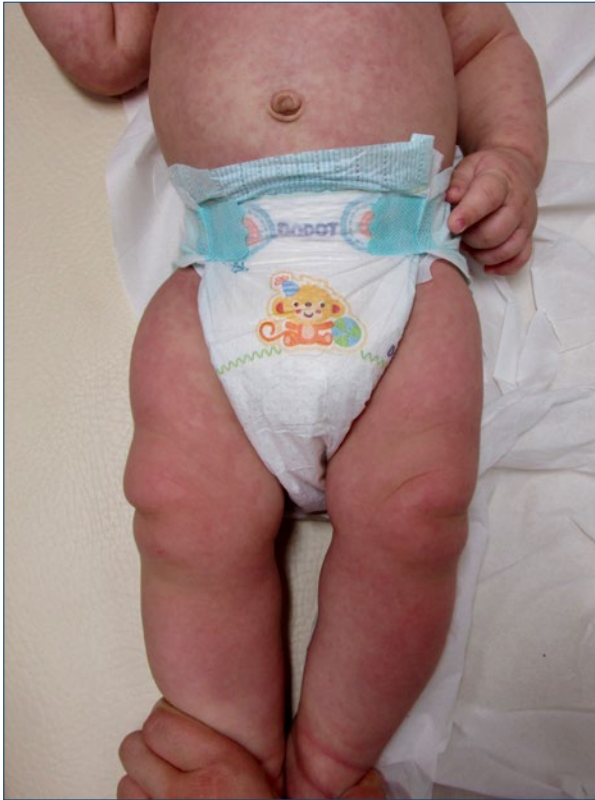

Figure 1. Extensive reticulated erythematous patch occupying the lower limbs.

Case report

We report the case of a six-month-old male that presented with a complex dermatosis with evolution since birth. He was otherwise healthy, with normal mental developmental milestones for his age. The cutaneous findings were asymptomatic, and family history was unremarkable.

Physical examination revealed an extensive reticulated erythematous patch that occupied the plants bilaterally and extended superiorly to both legs (Fig. 1). The lesion also affected the trunk, namely the right anterior chest wall, where it showed sharp demarcation at the midline (Fig. 2). It further extended to the abdominal and dorsolumbar regions. In addition, the patient had macrocephaly and gigantism of the hands and feet, with an acral furrowing of the skin (Fig. 3). He also presented with a striking “sandal gap-toe” (an increased gap between the first and second toes). Although the right lower limb had a larger circumferential diameter compared to the left, both limbs had the same length. Later on, during follow-up, he developed vaguely papillomatous plaque lesions located at the right cervical



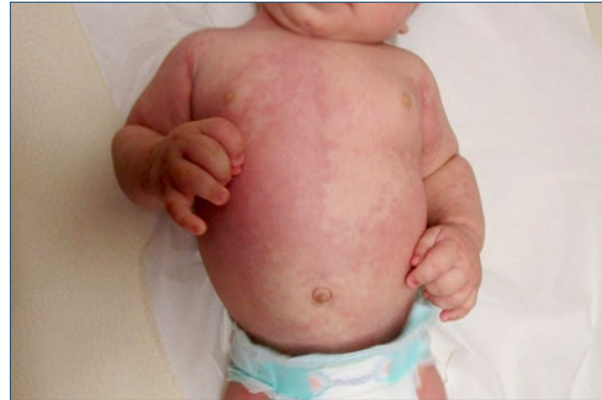

Figure 2. Reticulated erythematous patch of the right anterior chest wall, with a sharp demarcation at the midline.

region that extended to the right arm, suggestive of epidermal nevi.

Taking clinical picture into account, differential diagnosis of overgrowth syndrome was suggested. Lesional biopsy in the plantar region was performed, revealing multiple adipose tissue lobes accompanied by thick-walled vessels, numerous hypertrophied nerve bundles, and thickened collagen septa. These findings, although not specific, raise the hypothesis of hamartomatous hyperplasia. In addition, genetic testing was performed in lesional skin, revealing a *PIK3CA* mutation, and thus establishing the diagnosis of CLOVES syndrome. The patient remains under close monitoring by a multidisciplinary team of dermatology, neurology and orthopedics.

Discussion

PIK3CA-related overgrowth spectrum (PROS) designates a heterogeneous group of asymmetric overgrowth disorders caused by an activating somatic mutation in the *PIK3CA* gene¹. These mutations consequently lead to an abnormal activation of the phosphatidylinositol-3-kinase-AKT-mammalian target of rapamycin (PI3K-AKT-mTOR) pathway. CLOVES syndrome is an exceedingly uncommon entity considered to be part of the PROS. Its acronym stands for congenital lipomatous overgrowth (CLO), vascular anomalies (V), epidermal nevi (E), and skeletal deformities (S). There is considerable overlap with other entities associated with *PIK3CA* mutations, namely Klippel–Trenaunay syndrome.

Lipomatous overgrowth is a key sign, usually involving the back and trunk¹. It is present at birth, but



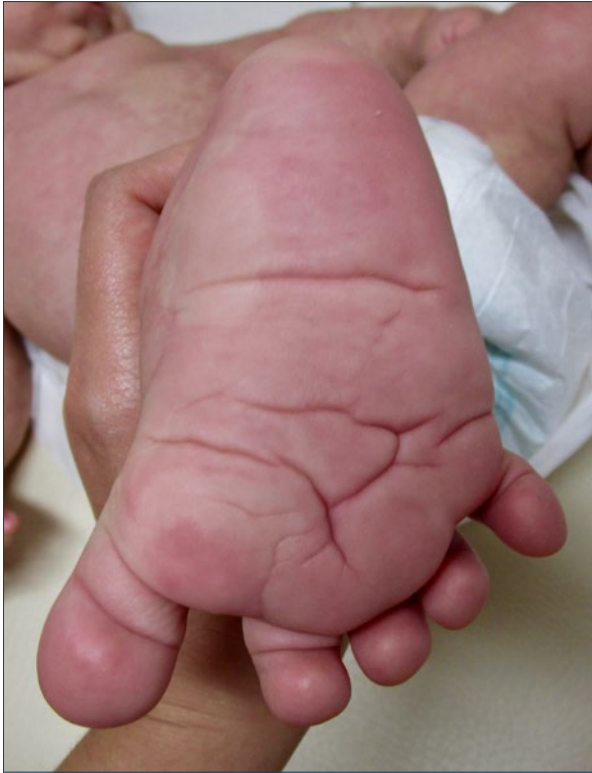

Figure 3. Gigantism of the feet, with acral skin furrowing.

their small size means that they occasionally go undetected until adulthood². These lipomatous masses grow progressively over time, sometimes infiltrating nearby structures, namely the abdominal cavity, retroperitoneum, mediastinum, pleura and medullary cavity, with subsequent morbidity³.

Vascular anomalies are another prominent finding in CLOVES syndrome, with a wide range of clinical manifestations. More often, patients have lymphatic, venous, and capillary malformations (slow-flow lesions). Lymphatic malformations can be microcystic, macrocystic, or combined and are frequently located adjacent to a thoracic or abdominal lipomatous mass. Capillary malformations can be frequently found overlying the lipomatous truncal masses, as well-demarcated, dark red patches; another common location is the extremities⁴. Venous malformations generally appear as bluish stains on the skin surface or soft and compressible masses at deeper skin sites. Large lesions such as phlebectasia of the thoracic or major central veins result in an increased risk for pulmonary embolism, especially when undergoing surgery⁵. A small percentage of patients also present with arteriovenous malformations (fast-flow lesions)⁶. Fast-flow lesions in a paraspinal location entail the risk for neurological deficits and are of major concern⁴.

Linear epidermal nevus is another one of the main characteristics of this syndrome. Clinically, multiple hyperkeratotic papillomatous papules that follow a linear path along Blaschko's lines or vascular or neural structures are seen. Lesions tend to grow slowly and become more verrucous until adolescence. Unlike those with Proteus syndrome (PS), patients with CLOVES syndrome do not develop connective tissue nevus.

Several skeletal deformities have been described in CLOVES syndrome, such as scoliosis, macrodactyly and the "sandal gap toe" sign (a distinctively widened space between the first and second toes)⁴. Leg length discrepancy and patellar chondromalacia have also been reported. Acral deformities are symmetrical and are often accentuated with growth, but not rapidly progressive. These deformities are commonly misdiagnosed as PS; nonetheless, the furrowed palms and soles in CLOVES patients are distinct from the cerebriform hypertrophy seen in PS⁷.

Neurological manifestations have also been described. They include neural tube defects, dysgenesis of the corpus callosum, noncontiguous abnormalities of the gray and white matter, ventriculomegaly and neuronal migration defects⁸. Some degree of neurological impairment has been reported in almost 50% of cases⁸.

Visceral anomalies also occur, namely splenic lesions, renal agenesis/hypoplasia and Wilms tumor. However, no cardiovascular, gastrointestinal, or hematopoietic abnormalities have been attributed to CLOVES syndrome⁴.

Taking into account the high complexity of the disease, therapeutical approach requires a multidisciplinary approach, including dermatologists, pediatric surgeons, orthopedists, and neurologists. Patients with CLOVES syndrome mainly receive supportive care based on mutilating and debulking surgery, sclerotherapy or pharmacological treatment with variable response. mTOR inhibitors like sirolimus, everolimus, and temsirolimus have shown good responses in some cases with a reasonable side effect profile. Nevertheless, a significant number of patients do not respond to sirolimus, showing clinical course progression and remaining in a life-threatening condition⁹. Further research and novel treatments are warranted.

The present case stands out given the rarity of this syndrome. It highlights a typical clinical constellation with prominent cutaneous findings. This case also emphasizes the dermatologist central role in the initial diagnostic approach of CLOVES syndrome, which subsequently implicates a multidisciplinary team for

therapeutic management. Early differentiation between other overgrowth syndromes within the PROS is important, namely because of the worse prognosis of Proteus.

What does this study add?

The present case stands out given the rarity of this syndrome. It highlights a typical clinical constellation with prominent cutaneous findings. This case also emphasizes the dermatologist central role in the initial diagnostic approach of CLOVES syndrome, which subsequently implicates a multidisciplinary team for therapeutic management. Early differentiation between other overgrowth syndromes within the PROS is important, namely because of the worse prognosis of Proteus.

Funding

None.

Conflicts of interest

None.

Ethical disclosures

Protection of human and animal subjects. The authors declare that the procedures followed were in accordance with the regulations of the relevant clinical research ethics committee and with those of the Code

of Ethics of the World Medical Association (Declaration of Helsinki).

Confidentiality of data. The authors declare that they have followed the protocols of their work center on the publication of patient data.

Right to privacy and informed consent. The authors have obtained the written informed consent of the patients or subjects mentioned in the article. The corresponding author is in possession of this document.

References

1. Kurek KC, Luks VL, Ayturk UM, Alomari AI, Fishman SJ, Spencer SA, *et al.* Somatic mosaic activating mutations in PIK3CA cause CLOVES syndrome. *Am J Hum Genet.* 2012;90(6):1108–15.
2. Fernandez-Pineda I, Fajardo M, Chaudry G, Alomari AI. Perinatal clinical and imaging features of CLOVES syndrome. *Pediatr Radiol.* 2010;40(8):1436–9.
3. Alomari AI. Comments on the diagnosis and management of CLOVES syndrome. *Pediatr Dermatol.* 2011;28:215–6.
4. Alomari AI. Characterization of a distinct syndrome that associates complex truncal overgrowth, vascular, and acral anomalies: a descriptive study of 18 cases of CLOVES syndrome. *Clin Dysmorphol.* 2009;18(1):1–7.
5. Alomari AI, Burrows PE, Lee EY, Hedequist DJ, Mulliken JB, Fishman SJ. CLOVES syndrome with thoracic and central phlebectasia: increased risk of pulmonary embolism. *J Thorac Cardiovasc Surg.* 2010;140(2):459–63.
6. Bloom J, Upton 3rd J. CLOVES syndrome. *J Hand Surg Am.* 2013;38(12):2508–12.
7. Biesecker LG, Peters KF, Darling TN, Choyke P, Hill S, Schimke N, *et al.* Clinical differentiation between Proteus syndrome and hemihyperplasia: description of a distinct form of hemihyperplasia. *Am J Med Genet.* 1998;79(4):311–8.
8. Gucev ZS, Tasic V, Jancevska A, Konstantinova MK, Pop-Jordanova N, Trajkovski Z, *et al.* Congenital lipomatous overgrowth, vascular malformations, and epidermal nevi (CLOVE) syndrome: CNS malformations and seizures may be a component of this disorder. *Am J Med Genet A.* 2008;146A(20):2688–90.
9. Triana P, Dore M, Cerezo VN, Cervantes M, Sánchez AV, Ferrero MM, *et al.* Sirolimus in the treatment of vascular anomalies. *Eur J Pediatr Surg.* 2017;27(1):86–90.