

Insights into the development of lentigo maligna and dysplastic nevi: spotlight on the possible relation with sartans, thiazides and nitrosamines

Um olhar sobre fatores de risco de lentigo maligno e nevos displásicos: ênfase na possível relação com sartans, tiazidas e nitrosaminas

Georgi Tchernev^a, Lorraine Joseph Kandathil^b, and Nikhil Oliveira^c

Onkoderma - Clinic for Dermatology, Venereology and Dermatologic Surgery, Onkoderma - Clinic for Dermatology, Venereology and Dermatologic Surgery, General Skobelev 26, Sofia, Bulgaria

ORCID: ^a0000-0002-0365-3504; ^b0000-0003-2045-6737; ^c0000-0003-1442-7040

Abstract

Since the alarming, yet prudent publication of the possible association of sartan use and development of various cancers in 2010, anti-hypertensive drugs (sartans and thiazide diuretics) have been closely monitored by various scientific and drug authoritarian bodies around the world. Fast forward 12 years, the number of scientific publications showing an increased risk of developing various types of cancer, including skin cancers, after sartan and/ or hydrochlorothiazide use is on the rise.

Case description: A 77-year-old male with arterial hypertension under treatment for approximately 3 years (2018-2022) with three different preparations containing sartans in combination with hydrochlorothiazide was observed with a pigmented lesion present on the left cheek for 2 years with clinical and dermatoscopic suspicion of lentigo maligna, confirmed by histopathology. Further three suspected dysplastic *naevi* were also identified on the back, two of them confirmed by histopathology. Possible drug-induced melanocytic lesions were suspected and his drug regimen was changed. The prognosis was favorable with a good post-operative outcome. **Conclusion:** The amount of data linking the use of hydrochlorothiazide alone or in combination with sartans and the development of melanomas or their precursors, is worrying. Given the additional disclosure of pharmaceutical companies about the existing elevated concentrations of nitrosamines in these two classes of antihypertensive drugs, the establishment of a causal relationship between the intake of a particular carcinogen and the development of a tumor or tumor precursor requires careful and detailed scrutiny. The extent to which sartan/hydrochlorothiazide used and the occurrence of the lentigo maligna, especially when shared data points in this direction, remains unclear. However, in clinical practice, it should be highly recognized.

Keywords: Melanoma. Lentigo maligna. Antihypertensive therapy. Sartans. Skin cancer. Hydrochlorothiazide.

Corresponding author:

*Nikhil Oliveira

E-mail: nikhil.oliveira@hotmail.com

Received: 08-04-2022

Accepted: 01-08-2022

DOI: 10.24875/PJDV.M22000037

Available online: 24-10-2022

Port J Dermatol and Venereol. 2022;80(3):235-240

www.portuguesejournalofdermatology.com

2797-5001 / © 2022 Portuguese Society of Dermatology and Venereology. Published by Permanyer. This is an open access article under the CC BY-NC-ND license (<http://creativecommons.org/licenses/by-nc-nd/4.0/>).

Resumo

Desde a publicação referente à possível associação entre o uso de sartans e o aparecimento de vários tipos de neoplasias em 2010, de forma prudente o uso de fármacos antihipertensores (sartans e diuréticos tiazídicos) tem estado sobre monitorização por várias entidades científicas e reguladoras do mercado a nível mundial. Nos 12 anos seguintes tem aumentado o número de publicações relacionados com o risco de desenvolver diferentes tipos de cancro, incluindo cancros cutâneos, com o uso de sartans e/ou hidroclorotiazida. **Caso clínico:** Um homem de 77 anos com hipertensão arterial tratado por cerca de 3 anos (2018-2022) com 3 diferentes fármacos contendo sartans e hidroclorotiazida foi observado com lesão pigmentada da hemiface esquerda com 2 anos de evolução e aspetos clínicos e dermatoscópicos de lentigo maligno, confirmado por histopatologia, e 3 lesões sugestivas de nevos displásicos no dorso também confirmados por histopatologia. Dada a possível relação das lesões melanocíticas com os fármacos estes foram suspensos e o resultado cirúrgico e o prognóstico foram favoráveis. **Conclusões:** São alarmantes os dados associando o aparecimento de melanomas ou seus percursores ao uso de hidroclorotiazida, de forma isolada ou em combinação com sartans. A informação adicional das companhias farmacêuticas da presença de nitrosaminas nestas duas classes de fármacos antihipertensores, permite equacionar alguma possível relação entre o ingestão deste potencial carcinogénico e o desensolvimento de neoplasias, o que requer escrutínio exaustivo. A verdadeira extensão da relação sartan/hidroclorotiazide e lentigo maligna é ainda desconhecida mas quando dados apontam nesse sentido, não a devemos desprezar na prática clínica.

Palavras-chave: Melanoma. Lentigo maligno. Terapêutica antihipertensiva. Sartans. Cancro cutâneo. Hidroclorotiazida.

Introduction

Problems with the development of cancer after the use of sartans (*angiotensin receptor blockers*) date back to 2010 when their first use in patients with hypertension was associated with a negligible increased risk of developing various (or any type) of cancer¹. Twelve years later, the same authors performed a meta-analysis with statistically “much more mature” considerations and concluded that the use of sartans for a longer period (over 2.5/3 years), as well as at the maximum daily dose, is clearly associated with a significant risk of developing cancer². However, the dilemma regarding the mentioned issues- “Sartans, Nitrosamines, and Cancer”—became even more relevant and significant only in 2018, when the Food and Drug Administration (FDA) officially announced contamination of drugs for blood pressure, namely sartans, with nitrosamines, defined for decades as one of the most potent mutagens / carcinogens³.

We present a patient who received three different types of sartans in combination with hydrochlorothiazide for about 3 years, who subsequently developed lentigo maligna in the left cheek, as well as two dysplastic *naevi*. The potential role of systemic medication (sartans and thiazide diuretics) and eventual contaminants in these drugs (nitrosamines) and important pathogenetic inducers for the development of melanoma and pre-melanoma melanocytic skin lesions is discussed.

Case description

A 77-year-old Caucasian male, phototype II, visited our policlinic for Dermatology, Venereology and Dermatologic Surgery in February 2022 with a primary complaint of a pigmented lesion on the left cheek (**Fig. 1A**), first noticed in January 2020 and which increased in size and discoloration over the last 2 years. Arterial hypertension diagnosed 11 years prior has been under treatment with olmesartan/hydrochlorothiazide 20/12.5 mg id for 2 months in 2018, followed by irbesartan/hydrochlorothiazide 150/12.5 mg id for 3 months in 2019 and since then telmisartan/hydrochlorothiazide 80/12.5 mg for about 2.5 years. No other drug history was reported.

Past medical history also revealed a prior malignant melanoma on the left arm surgically removed with an overall margin of 2 cm without performing an sentinel lymph node (SLN) biopsy with a thickness >2.5 mm with infiltration into the reticular dermis (Clark IV), without invasion of the lymphatic and venous vessels (T3aN0M0) and no evidence of disease progression on imaging studies on 2015, 2017, and 2019. Other compound nevi without dysplasia were removed on the left pectoral region back in 2015 and 2018. The patient reported no allergies or prior history of significant sun exposure, no family history of skin and other malignancies, including melanoma and social and living conditions were unremarkable.

Dermatological examination in 2022 showed a superficially spreading solitary macule measuring roughly 0.9 cm in diameter on the patient's left cheek



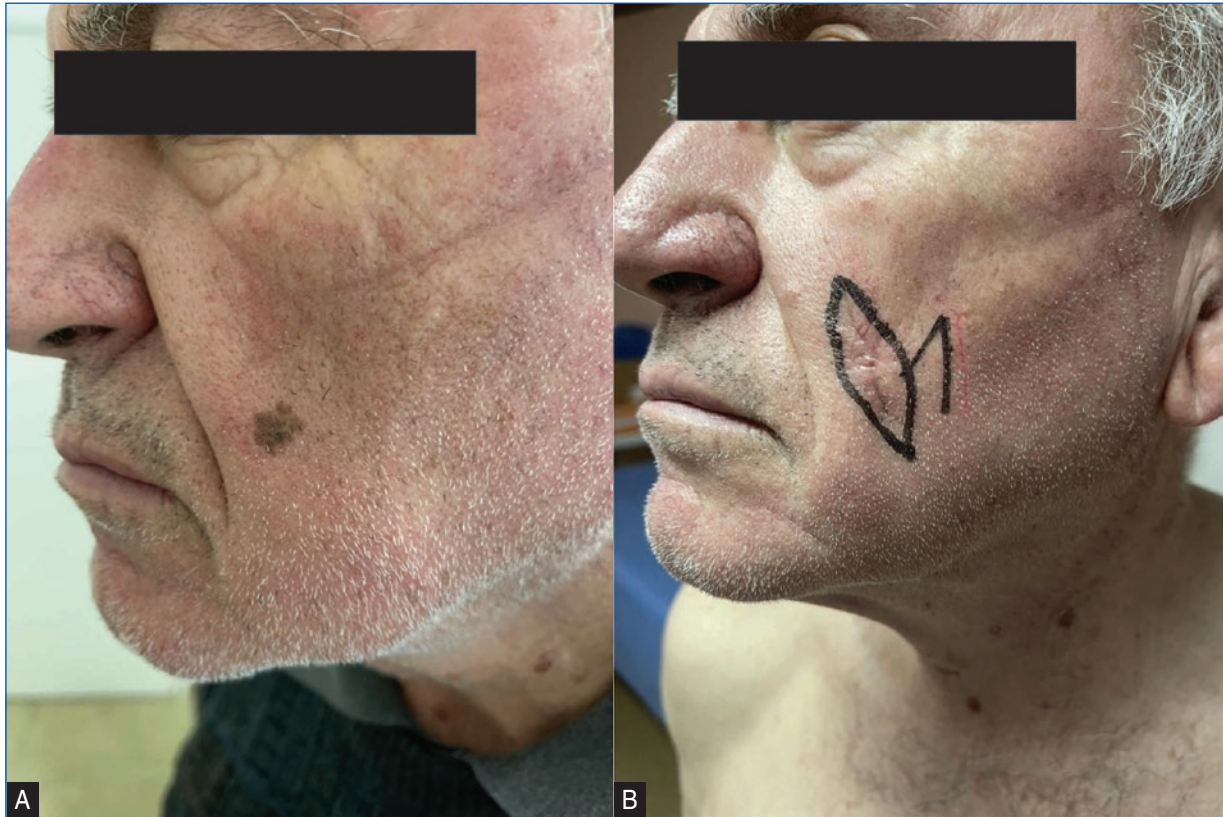

Figure 1. **A:** single superficially spreading, asymmetrical, hyperpigmented lesion on the left buccal region. Uneven borders, clear demarcation with varying shades of discoloration observed, confirmed as a melanoma on histopathology. **B:** clinical image of re-excision with preoperative surgical safety markings of an additional 1 cm in all directions.

region, next to the nasolabial fold (Fig. 1A) and three additional, irregularly shaped melanocytic *naevi* on the back (Fig. 2). The facial lesion was asymmetrical, unevenly bordered and with clear demarcated zones of varying shades of discoloration, mostly pronounced in its infero-lateral area, which according to the clinical and dermatoscopic evidence, was diagnosed as lentigo maligna. The other lesions localized on the scapular region, infra-scapular, and lumbar regions had positive ABCD criteria (asymmetry, irregular borders, discoloration, and diameter > 6 mm) (Fig. 2), and were diagnosed as melanocytic *naevi* with dysplasia.

With the suspicion that telmisartan/hydrochlorothiazide might contribute to the melanocytic lesions this medication was discontinued and an alternative treatment regimen of torsemide 10 mg/day, moxonidine 0.4 mg/day and flecainide acetate 100 mg 2id was prescribed with good blood pressure control.

The facial lesion was removed, under local anesthesia, in the form of an elliptical excision with a resection field of 0.1-0.3 cm and as histopathology confirmed a melanoma *in situ*, lentigo maligna type, a secondary

excision for an additional surgical safety margin of 1 cm in all directions was performed (Fig. 1B) with clean resection margins. Histopathology of the three melanocytic *naevi* in the back confirmed dysplastic melanocytic *naevi* in two of them, with clean resection margins. Post-operative outcome was positive with good signs of wound healing for all four lesions. A 4-week follow-up visit showed no signs of complication or other concerns.

Discussion

As a subtype of melanoma *in situ*, lentigo maligna clinically presents in areas of sun-exposed skin and is more common in the elderly population⁴. This is due to chronic UV radiation as a key risk factor that has been shown to propagate BRAF, KIT, and TP53 mutations in melanoma^{4,5}. Patients who develop melanoma are also at a higher risk of developing further or recurrent melanocytic lesions⁵. While many factors may influence the initiation and/or potentiation of such cancers, the exact etiological agent cannot be properly established⁵. As a result, identification of every possible risk factor is



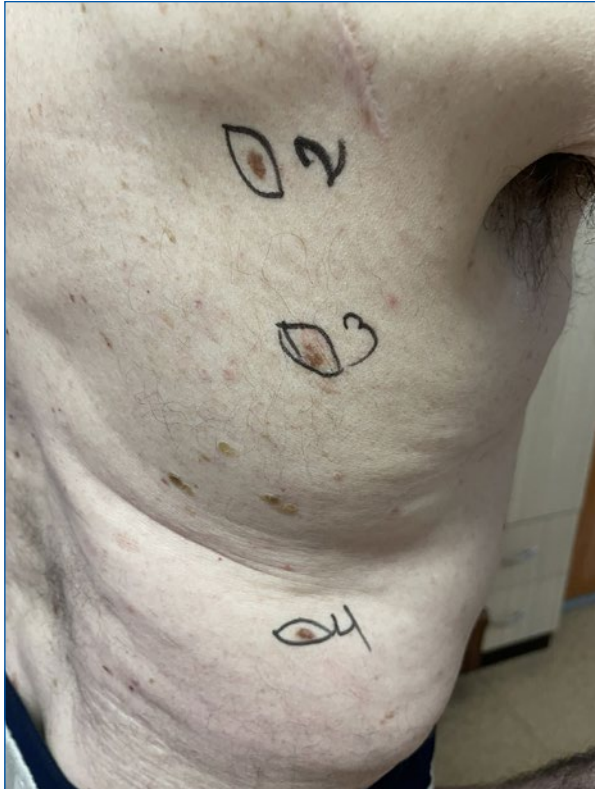

Figure 2. Additionally, three melanocytic naevi on the back.

essential for achieving further cancer prevention. Antihypertensive drugs, such as sartans and thiazide diuretics, as well as non-antihypertensives such as ranitidine and metformin, have been found to be associated with an increased risk of developing both cutaneous as well as non-cutaneous cancers^{6,7,20,21}. The exact mechanism is largely unknown but there is increasing evidence suggesting the contamination of these drugs with nitrosamine is the main culprit^{6,7}.

One of the latest or most recent scientific publications from 2021 emphasizes the importance of nitrosamine-contaminated valsartan and the risk of cancer⁸. Statistical analysis indicates a 3-fold to 4-fold increased risk of developing cancer (per 100,000 people) in the presence of N-Nitrosodimethylamine (NDMA) or N-Nitrosodiethylamine (NDEA) contamination⁸. The first experimental data from 2018 linked sartans, and in particular losartan, with the possibility of potentiating metastasis of pre-existing melanoma cells in the laboratory⁹. The ability of sartans (again losartan) to potentiate melanogenesis/carcinogenesis was confirmed in a subsequent multi-center experimental study a year later¹⁰. The limitation of both laboratory tests is mainly the lack of data on whether the active substance used

(losartan) contains or is contaminated with nitrosamines such as NDMA, NDEA for example.

Clinical data from retrospective observations available in the literature, are even more interesting and completely support this relation^{11,12}. A retrospective analysis conducted in 2015 in patients taking sartans found that a long-term low dose of sartans was associated with a 53% risk of developing melanoma (OR: 1.53: 95% CI [1.05-2.23]), while long-term high-dose sartans have been associated with a 44% risk of developing melanoma (OR: 1.44: 95% CI [0.56-3.69])¹¹. In 2017, an even more comprehensive retrospective analysis of an American team tracking the development of various forms of skin cancer after antihypertensive drugs concluded that:

1. Monotherapy with angiotensin receptor blocker could be associated with the development of melanoma, with a risk ranging between 24 and 225% depending on its stratification: unadjusted odds ratio (95% confidence interval): 2.25 (1.73-2.94)/adjusted OR (95% CI): 1.24 (0.54-2.85)¹², and
2. Monotherapy with thiazide diuretic is associated with a relatively constant risk of developing melanoma (with and without risk stratification): unadjusted OR (95% CI): 2.06 (1.59-2.66)/adjusted OR (95% CI): 1.82 (1.01-3.82)¹².

In both clinical studies, there were no data on whether patients were taking preparations contaminated with nitrosamines or “purely” free from this component^{11,12}. Nevertheless, analyzing the shared data¹², it could be concluded that in certain cases (combined use of sartans and hydrochlorothiazide) the risk of developing melanoma could be increased up to 4-fold.

Also, in the world literature described, there are several clinical reports of melanoma developing after monotherapy with sartans or sartans in combination with hydrochlorothiazide¹³⁻¹⁷. The single casuistry is also supported by large-scale, albeit still retrospective, follow-up of patients taking hydrochlorothiazide and developing melanoma, similar to the lentigo-maligna type, as in our case¹⁸. They found a 57% risk of developing lentigo maligna after taking hydrochlorothiazide¹⁸.

The potential contamination of diverse types of medications with nitrosamines has been associated since 2021 with a possible risk of developing melanoma in the bulletins of DRUG WATCH/FDA^{19,20}. Therefore, in practice, it is quite possible that the nitrosamine NDMA, found in medications such as

ranitidine or sartans (according to the FDA Bulletin 2021), can contribute to the potentiation/induction of melanoma^{19,20}. Interestingly, however, and although there is no evidence in the literature (or no single publication) on the development of melanoma after taking NDMA-contaminated ranitidine, melanoma is listed in the 2021 FDA/Drug Watch bulletin as a potential candidate for compensatory claims related to the same drug- ranitidine^{19,20}. However, for unknown reasons, NDMA does not appear in the FDA/DRUG WATCH compensation claims bulletin for medicines containing sartans or sartans/hydrochlorothiazide contaminated or potentially contaminated with NDMA. It is more conspicuous now, after Pfizer, one of the biggest pharmaceutical companies worldwide has conducted voluntary nationwide recalls of the drug quinapril hydrochlorothiazide due to the presence of nitrosamine above the acceptable daily intake (ADI) level²¹. With this data, alongside the vast recalls from the FDA, it is clearly evident that nitrosamine contamination within sartans, thiazide diuretics and other drugs like ranitidine and metformin is a major issue^{19,21}.

It cannot be refuted that nitrosamines, as carcinogens, can initiate and even potentiate tumorigenesis in melanoma²². Studies have also shown that patients actively taking valsartan with a combination of hydrochlorothiazide have developed cancers including colon carcinoma, Kaposi sarcoma besides cutaneous melanoma^{23,24}. While certain meta-analyses suggest “no-associated risk” between anti-hypertensives and skin cancer^{25,26}, it is not clear whether the drug batches were contaminated with nitrosamines or not, which may also depend on the geographical regions and stricter controls of contamination during the manufacturing process. The vast diversity in such meta-analytical data, especially when there are other scientific publications, including meta-analyses, opposing these findings^{1,2,6-18}, suggests perhaps an underlying issue is being missed. The step up in international inspections and the subsequent findings of elevated nitrosamine contamination, as well as the vast recalls of drug batches (by FDA, and now Pfizer) in antihypertensives and other commonly prescribed drugs such as ranitidine and metformin due to nitrosamine contamination merits further assessment by the scientific community¹⁹⁻²¹.

Although our patient did not report any prior history of sunburn, it is difficult to rule out the role UV exposure. But, it is important not to rule out other possible risk factors, especially the possible nitrosamine contaminated batches of olmesartan, irbesartan, and

telmisartan in combination with hydrochlorothiazide (also a potential nitrosamine contaminated drug) that he took for 3 years.

With the recent introduction of permissible concentrations of nitrosamines in antihypertensive drugs, the additional risk of a cumulative effect also cannot be ruled out, especially as there have been three different drugs (in combination with hydrochlorothiazide) used by the patient²⁷. Interestingly, foods, water, and tobacco that are known to have small amounts of nitrosamine have been unaccounted for and could tip the balance over the ADI level, even if trace amounts were found in each individual drug for example²⁸. The lack of follow-up evidence especially with the calculation of such data can be problematic to discern the real culprit behind the pathological process of such cancers. Although these associations are difficult to ascertain from isolated case reports, it is important not to disregard the increasingly troubling data that ultimately affects the patient on an individual level and strengthen the relation between sartans, nitrosamines, and melanoma¹¹⁻¹⁷.

In the present case, the patient developed a melanocytic lesion prior to starting his medication in 2019, therefore the pathological mechanisms are most likely multifactorial in nature, especially with his advanced age and possible long-term UV exposure. However, the possible role of sartans (in a combination of hydrochlorothiazide), particularly through nitrosamine contamination, should not be ignored, as nitrosamines are known not just to initiate tumorigenesis through induction of genetic mutagenesis but also to potentiate and facilitate neoplastic progression²⁷⁻²⁹. This potentiating effect could explain the short-term exposure in our patients. Additionally, photosensitization of the thiazide diuretic attributed to TP53 mutations and subsequent risk of melanoma may also play a role in the initiation of tumorigenesis alongside a cumulative effect UV radiation²⁹. Such observations warrant a closer assessment of these drugs and addressing the nitrosamine contamination as well as the underlying synergism with other risk factors are the next steps in the right direction.

Conclusions

We present an interesting patient with arterial hypertension treated for approximately 3 years (2018-2022) with 3 different preparations containing olmesartan, irbesartan, and telmisartan, all in combination with hydrochlorothiazide, who developed lentigo maligna and dysplastic naevi. The potential role of sartans,

nitrosamines, and hydrochlorothiazide as possible triggers of carcinogenesis are discussed.

Ethical disclosures

Protection of human and animal subjects. The authors declare that the procedures followed were in accordance with the regulations of the relevant clinical research ethics committee and with those of the Code of Ethics of the World Medical Association (Declaration of Helsinki).

Confidentiality of data. The authors declare that they have followed the protocols of their work center on the publication of patient data.

Right to privacy and informed consent. The authors have obtained the written informed consent of the patients or subjects mentioned in the article. The corresponding author is in possession of this document.

References

- Sipahi I, Debanne SM, Rowland DY, Simon DI, Fang JC. Angiotensin-receptor blockade and risk of cancer: meta-analysis of randomised controlled trials. *Lancet Oncol.* 2010;11:627–36. DOI: 10.1016/S1470-2045(10)70106-6
- Sipahi I. Risk of cancer with angiotensin-receptor blockers increases with increasing cumulative exposure: meta-regression analysis of randomized trials. *PLoS One.* 2022;17:e0263461. DOI: 10.1371/journal.pone.0263461
- Tchernev G, Temelkova I. Valsartan induced melanoma?! First description in medical literature! *Open Access Maced J Med Sci.* 2018;6:2378–80. DOI: 10.3889/oamjms.2018.517
- DeWane ME, Kelsey A, Oliviero M, Rabinovitz H, Grant-Kels JM. Melanoma on chronically sun-damaged skin: lentigo maligna and desmoplastic melanoma. *J Am Acad Dermatol.* 2019;81:823–33. DOI: 10.1016/j.jaad.2019.03.066
- Sanna A, Harbst K, Johansson I, et al. Tumor genetic heterogeneity analysis of chronic sun-damaged melanoma. *Pigment Cell Melanoma Res.* 2020;33:480–9. DOI: 10.1111/pcmr.12851
- Tchernev G, Oliveira N, Kandathil LJ, Dimchova N, Terziev I, Patterson JW. Telmisartan and/or nitrosamine induced prostate carcinoma and atypical fibroxanthoma: first report in world literature. *Medical Review (Bulgarian).* 2022;58: 65–7
- McGwin G. The association between ranitidine use and gastrointestinal cancers. *Cancers (Basel).* 2020;13:24. DOI: 10.3390/cancers13010024
- Li K, Ricker K, Tsai FC, Hsieh CJ, Osborne G, Sun M, et al. Estimated cancer risks associated with nitrosamine contamination in commonly used medications. *Int J Environ Res Public Health.* 2021;18:9465. DOI: 10.3390/ijerph18189465
- Olschewski DN, Hofschröer V, Nielsen N, Seidler DG, Schwab A, Stock C. The angiotensin II type 1 receptor antagonist losartan affects NHE1-dependent melanoma cell behavior. *Cell Physiol Biochem.* 2018;45:2560–76. DOI: 10.1159/000488274
- Renziehausen A, Wang H, Rao B, Weir L, Nigro CL, Lattanzio L, et al. The renin angiotensin system (RAS) mediates bifunctional growth regulation in melanoma and is a novel target for therapeutic intervention. *Oncogene.* 2019;38:2320–36. DOI: 10.1038/s41388-018-0563-y
- Schmidt SA, Schmidt M, Mehnert F, Lemeshow S, Sørensen HT. Use of antihypertensive drugs and risk of skin cancer. *J Eur Acad Dermatol Venereol.* 2015;29:1545–54. DOI: 10.1111/jdv.12921
- Nardone B, Majewski S, Kim AS, Kiguradze T, Martinez-Escala EM, Friedland R, et al. Melanoma and non-melanoma skin cancer associated with angiotensin-converting-enzyme inhibitors, angiotensin-receptor blockers and thiazides: a matched cohort study. *Drug Saf.* 2017;40:249–55. DOI: 10.1007/s40264-016-0487-9
- Tchernev G, Patterson JW. Telmisartan/hydrochlorothiazide-induced nevus-associated cutaneous melanoma: first report in the medical literature. *Expert Rev Clin Pharmacol.* 2021;14:289–93. DOI: 10.1080/17512433.2021.1890581
- Tchernev G, Bitolska A, Patterson JW. Telmisartan (and/or nitrosamine) - induced occult melanoma: first reported case in world literature. *Expert Rev Clin Pharmacol.* 2021;14:1075–80. DOI: 10.1080/17512433.2021.1938547
- Tchernev G, Temelkova I. Drug-induced melanoma: irbesartan induced cutaneous melanoma! First description in the world literature! *Open Access Maced J Med Sci.* 2019;7:114–6. DOI: 10.3889/oamjms.2019.042
- Tchernev G, Temelkova I. Irbesartan induced cutaneous melanoma! Second case in the medical literature! *Open Access Maced J Med Sci.* 2019;7:121–3. DOI: 10.3889/oamjms.2019.043
- Tchernev G, Temelkova I. Olmesartan/valsartan induced giant achromatic cutaneous melanoma: “modified” one-step surgical approach with favourable outcome. *J Biol Regul Homeost Agents.* 2019;33:1775–7.
- Habel LA, Achacoso N, Fireman B, Pedersen SA, Pottegård A. Hydrochlorothiazide and risk of melanoma subtypes. *Pharmacoepidemiol Drug Saf.* 2021;30:1396–401. DOI: 10.1002/pds.5266.
- Llamas, M., 2021. Does Zantac Cause Cancer? *Zantac Cancer Risk & Recall* [cited 2022 May 24]. Available from: <https://www.drugwatch.com/zantac/does-zantac-cause-cancer/>
- U.S. Food and Drug Administration. FDA Alerts Patients and Health Care Professionals to Nitrosamine Impurity Findings in Certain Metformin Extended-Release Products. 2020 May 28; [cited 2022 May 24]. Available from: [https://www.fda.gov/news-events/press-announcements/fda-alerts-patients-and-health-care-professionals-nitrosamine-impurity-findings-certain-metformin./](https://www.fda.gov/news-events/press-announcements/fda-alerts-patients-and-health-care-professionals-nitrosamine-impurity-findings-certain-metformin/)
- Pfizer voluntary nationwide recall of lots of ACCURETIC™, (quinapril hcl/hydrochlorothiazide), quinapril and hydrochlorothiazide tablets, and quinapril hcl/hydrochlorothiazide tablets due to N-nitroso- Quinapril content [Internet] Pfizer 2022 [cited 2022May24] Available from: <https://www.pfizer.com/news/press-release/press-release-detail/pfizer-voluntary-nationwide-recall-lots-accurectm>
- Keeney AH, Waddell WJ, Perraut TC. Carcinogenesis and nicotine in malignant melanoma of the choroid. *Trans Am Ophthalmol Soc.* 1982;80:131–42.
- Pottegård A, Kristensen KB, Ernst MT, Johansen NB, Quartarolo P, Hallas J, et al. Use of N-nitrosodimethylamine (NDMA) contaminated valsartan products and risk of cancer: Danish nationwide cohort study. *BMJ* 2018;362:k3851 DOI: 10.1136/bmj.k3851
- Tchernev G, Poterov G. Drug induced cancers: simultaneously development of cutaneous melanoma, colon carcinoma and kaposi sarcoma under valsartan/ hydrochlorothiazide. *Clin Res Dermatol Open Access.* 2020;7:1–8. DOI: 10.15226/23781726/7/4/001127
- Gandini S, Palli D, Spadola G, Bendinelli B, Coccorocchio E, Stanganelli I, et al. Anti-hypertensive drugs and skin cancer risk: a review of the literature and meta-analysis *Crit Rev Oncol Hematol.* 2018;122:1–9. DOI: 10.1016/j.critrevonc.2017.12.003
- Cassano N, Di Stefani A, A Vena G, Peris K. Antihypertensive drugs and risk of skin cancer. *G Ital Dermatol Venereol.* 2018;153:672–84. DOI: 10.23736/S0392-0488.18.05870-4
- Tchernev G, Oliveira N, Kandathil LJ, Patterson JW. Valsartan (or/and nitrosamine) induced BCC and dysplastic nevi: current insights. *Clin Res Dermatol Open Access.* 2021;8:1–6. DOI: 10.15226/2378-1726/8/5/001147
- Adamson RH, Chabner BA. The finding of N-Nitrosodimethylamine in common medicines. *Oncologist.* 2020;25:460–2. DOI: 10.1634/theoncologist.2020-0142
- Kreutz R, Algharably EAH, Douros A. Reviewing the effects of thiazide and thiazide-like diuretics as photosensitizing drugs on the risk of skin cancer. *J Hypertens.* 2019;37:1950–8. DOI: 10.1097/HJH.0000000000002136