

Drug-induced lupus erythematosus

Lúpus eritematoso induzido por fármacos

Ana L. Gouveia¹ and Margarida Gonçalo^{1,2,a*}

¹Faculdade de Medicina, Universidade de Coimbra; ²Serviço de Dermatologia, Centro Hospitalar e Universitário de Coimbra. Coimbra, Portugal
^aORCID: 0000-0001-6842-1360

Abstract

Drug-induced lupus erythematosus is an autoimmune disease with unexpected onset after treatment with certain drugs. Clinically, this disease is very similar to idiopathic lupus erythematosus, although its manifestations are typically milder. In addition, the laboratory and histological changes of the induced forms are also not significantly different from the idiopathic condition, sometimes making the diagnosis of the drug-induced form a challenge for clinicians. This entity has been gaining relevance in the clinical setting and the number of drugs associated with it has been increasing, mainly due to the emergence of new biological therapies with a strong causal link with drug-induced lupus, such as tumor necrosis factor-alpha inhibitors. However, there are still no universally accepted diagnostic criteria to identify this disease, and information about its pathophysiology is still somewhat scarce, making it difficult to predict the most likely culprit drugs before there are enough reports to establish a strong link. In addition, although some risk factors have shown susceptibility for certain individuals, they are not yet fully understood. Given the possibility of disease reversal by the withdrawal of the offending drug, it is extremely important to be aware of the possible implication of a drug in the pathogenesis of this disease, and for clinicians who approach patients with lupus manifestations, particularly cutaneous manifestations, it is mandatory to look for the onset of new drugs used by the patient. This review will systematize the current knowledge about this drug-induced lupus, in terms of pathophysiology, clinical, histopathological, and laboratory manifestations, diagnosis, and treatment, as well as the most commonly implicated drugs.

Keywords: Drug-induced lupus erythematosus. Cutaneous lupus erythematosus. Subacute cutaneous lupus erythematosus. Chronic cutaneous lupus erythematosus. Anti-TNF α . COVID-19.

Resumo

O lúpus eritematoso induzido por fármacos (LEIF) é uma doença autoimune com aparecimento inesperado após o tratamento com determinados fármacos. Clinicamente, é muito semelhante ao lúpus eritematoso idiopático, ainda que as suas manifestações sejam tipicamente mais leves. Adicionalmente, as alterações laboratoriais e histológicas das formas induzidas também não são significativamente diferentes dos quadros idiopáticos, tornando, por vezes, o diagnóstico da forma induzida por fármacos um desafio para os clínicos. Esta entidade tem ganho cada vez mais relevância no contexto clínico e o número de fármacos associados tem vindo a aumentar, principalmente devido ao aparecimento de novas terapias biológicas com forte ligação causal com o lúpus induzido por fármacos, como os inibidores do fator de necrose tumoral alfa (anti-TNF α). Contudo, ainda não existem critérios de diagnóstico universalmente aceites para a identificação desta doença e a informação

*Correspondence:

Margarida Gonçalo
Email: mgoncalo@fmed.uc.pt
2795-501X / © 2023 Portuguese Society of Dermatology and Venereology. Published by Permanyer. This is an open access article under the CC BY-NC-ND license (<http://creativecommons.org/licenses/by-nc-nd/4.0/>).

Received: 12-07-2023

Accepted: 19-07-2023

DOI: 10.24875/PJDV.23000061

Available online: 17-07-2023

Port J Dermatol and Venereol. 2023;81(3):187-196

www.portuguesejournalofdermatology.com

acerca da sua patofisiologia ainda é algo escassa, o que torna difícil de prever os fármacos mais prováveis de a causar antes que haja número suficiente de relatos para estabelecer uma ligação. Além disso, apesar de já terem sido propostos alguns fatores de risco associados a uma maior suscetibilidade em alguns indivíduos, estes ainda não estão completamente esclarecidos. Face à possibilidade de reversão do quadro após a suspensão do fármaco, o alerta para o possível contributo de fármacos na patogenia de lúpus eritematoso é de extrema importância e deve estar presente no diagnóstico diferencial dos clínicos que abordam doentes com manifestações lúpicas, nomeadamente cutâneas, e que iniciaram novos fármacos. Nesta revisão far-se-á uma sistematização do conhecimento atual acerca do lúpus eritematoso induzido por fármacos, em termos de patofisiologia, manifestações clínicas, histopatológicas e laboratoriais, diagnóstico e tratamento, assim como os fármacos mais comumente implicados.

Palavras-chave: Lúpus eritematoso induzido por fármacos. Lúpus eritematoso cutâneo. Lúpus eritematoso cutâneo subagudo. Lúpus eritematoso cutâneo crónico. Anti-TNF α . COVID-19.

Introduction

Drug-induced lupus erythematosus (Di-LE) is an autoimmune phenomenon¹ that can affect the skin and/or multiple body systems, with a phenotype typically similar to idiopathic lupus erythematosus (LE). It occurs after chronic exposure to a particular drug (usually over months or years of use) and tends to resolve after drug discontinuation². This entity has been gaining more and more relevance in clinical practice, currently considered to represent approximately 15% of all causes of LE³.

As with idiopathic LE, Di-LE can be classified into drug-induced systemic LE (Di-SLE) and drug-induced cutaneous LE (Di-CLE), presenting either as the subacute or chronic subtype⁴. The differential diagnosis between drug-induced and idiopathic cases can be a challenge since clinical aspects, serology, and histopathology are identical⁵. However, they tend to differ in the extent to which they involve different organs and in their clinical course, since Di-LE usually presents as a milder clinical picture with fewer complications².

Drugs can either unmask clinically silent LE, induce LE exacerbations in a patient that has already been diagnosed (as reported with abatacept⁶), or trigger a “lupus-like” syndrome, which is the most frequent case².

There is difficulty in diagnosing this entity due to the lack of validated criteria, but it is important to draw attention to the relevance of timely identification of Di-LE and suspension of the culprit drug, which may allow disease remission. With a low awareness of this condition, the aim of this review is to systematize current knowledge about pathophysiology, clinical, and serological disease manifestations, with an update of associated drugs.

Epidemiology

Di-LE may account for approximately 15% of all LE cases³. It occurs mainly between 55 and 60 years of

age⁷, mostly in females and Caucasians⁸, but there are also rare pediatric cases reported in patients under treatment with infliximab, carbamazepine⁴, and valproic acid⁹.

Pathogenesis of drug-induced LE

The pathogenesis of Di-LE remains poorly understood. The fact that several drugs with distinct chemical structures and different pharmacological actions may be associated with Di-LE contributes to the hypothesis that multiple mechanisms are involved, and, in some cases, they may coexist². Genetic susceptibility, drug biotransformation, and epigenetic dysregulation, with changes in innate and adaptive immune response seem to be involved⁴.

Given the usual rapid clinical improvement after drug discontinuation, the autoimmune response in Di-LE can be considered as a transient change in immune response and not a significant affectation of the immune tolerance as in idiopathic LE². The risk of a drug to induce Di-LE increases with the number of changes that it causes in the individual's immunity. Procainamide and hydralazine, two of the drugs most frequently associated with Di-LE, induce changes both in the innate and adaptive immune response².

Genetic susceptibility

Genetic susceptibility is evident in Di-LE, but risk factors are different for each drug. Human leukocyte antigens (HLA) DR2, DR3, DR4², and HLA-B8³ have been associated with an increased risk for Di-LE induced by minocycline, terbinafine, and hydralazine². Hereditary complement deficiencies, namely, C4 null allele² and selective immunoglobulin A (IgA) deficiency, particularly with concomitant HLA-B8 and DR3

haplotypes, have also been hypothesized as risk factor for Di-LE¹⁰.

The slow acetylation phenotype may be a risk factor as some drugs inducing Di-LE, such as procainamide and hydralazine, are metabolized by acetylation through the enzyme N-acetyltransferase⁴ and, therefore, slow acetylators may accumulate more antibody-inducing metabolites².

A family history of SLE or Di-LE¹¹ or a personal history of another connective tissue disease¹² may also be considered a risk factor, as reported for terbinafine³.

Epigenetic dysregulation and autoreactivity/loss of tolerance

Biotransformed drugs and some of their metabolites are responsible for altering the epigenetic properties of B- and T-cells, leading to the formation of autoreactive cells that can induce Di-LE⁴.

Both hydralazine and procainamide inhibit DNA methylation in T-cells by decreasing the activity of DNA methyltransferase-1⁴ and hypomethylation of T-cell DNA which can alter gene expression profiles and, consequently, T-cell function⁸. This also results in increased expression of lymphocyte function-associated antigen 1 (LFA-1), leading to increased T-cell reactivity and loss of peripheral tolerance⁴, which may also occur in idiopathic SLE².

In addition, reactive metabolites of procainamide and hydralazine can interfere with central T-cell tolerance, leading to the production of autoreactive T-cells, with hydralazine leading B-cells to produce anti-histone antibodies (H2A-H2B-DNA)⁴.

Drug-induced alterations in innate and adaptive immunity

Drugs and/or their reactive metabolites can activate several pathways within the innate immune response and, therefore, enhance the presentation of self-peptides inducing autoimmunity or they can function as haptens and bind to macromolecules triggering an immune response with activation of autoreactive T and B lymphocytes, for example, by antigen mimicry⁴. Given the time lag between drug exposure and onset of clinical and serological abnormalities, the biotransformation of the drug into reactive metabolites is probably responsible for autoimmunity, rather than the drug itself¹.

Inhibition of the classical complement pathway can also contribute to the pathogenesis of the Di-LE, as in the case of hydralazine, penicillamine, isoniazid, and

metabolic products of procainamide⁴. These drugs can inhibit the covalent binding of complement factor C4 (classical pathway), increasing the concentration of circulating immune complexes by decreasing their clearance⁴.

Quinidine and procainamide inhibit the removal of apoptotic cells by macrophages which allow a greater number of self-antigens to remain longer in circulation and enhance autoantibody formation⁴.

Neutrophil extracellular traps (NETs), formed on neutrophil death/apoptosis and consisting of extrusion of a “network” of nuclear DNA and cytosolic proteins, have an important role in host defense, but increased NET formation (NETosis) and/or decreased NET clearance has been associated with different autoimmune diseases, including Di-LE². NETs function as a source of nuclear material rich in autoantigens and granule proteins that enhance the formation of autoantibodies or autoreactive T-cells⁴. In addition, they can cause direct toxicity in host tissues, especially in blood vessels².

Both hydralazine and procainamide promote NETosis, the first by increasing calcium influx and activation of peptidyl arginine-deiminase-4 that mediates chromatin decondensation¹³ and the latter by activating the muscarinic receptors of neutrophils⁴ and propylthiouracil increases the production and decreases the clearance of NETs². However, other Di-LE-inducing drugs such as minocycline and clozapine do not lead to NET formation².

Procainamide oxidation by activated neutrophils produces hydroxylamine (PAHA, a toxic metabolite) that combines with neutrophil myeloperoxidase (MPO) and creates cytotoxicity⁴ and hydralazine binds to MPO in intracytoplasmic neutrophil granules enhancing the release of cytotoxic and cell death products^{13,14}. This type of MPO-induced cytotoxicity enhanced by drug-causing LE *in vivo* is related to their ability to serve as a substrate for MPO *in vitro*⁷.

Type I interferons are involved in antiviral response and in bridging innate and adaptive immunity in normal individuals, but these type I interferons have been recognized as an important pathogenic factor in idiopathic SLE. They can be induced by viral particles or by DNA fragments, exposed namely after cell apoptosis or NETs¹⁵, and a chronic type I IFN production with a strong “type I IFN signature”, particularly in the skin, has emerged as a major marker in SLE and CLE¹⁶.

Reinforcing the role of type I interferons, there are reports of Di-LE in patients on treatment with IFN- α and IFN- α , but specially with IFN- α , estimated to occur in

0.15-0.7%¹⁷⁻¹⁹. These cases differ from Di-LE caused by other drugs as they lead to a higher frequency of anti-DNA antibodies (50%) and frequently have cutaneous involvement, also reinforcing the high involvement of type I IFN in CLE¹⁶.

Pathogenesis of Di-CLE

As for SLE, pathomechanisms involved in cutaneous disease are also multifactorial, but it is still uncertain whether similar pathways are responsible for cutaneous disease. The exception is the formation of NETs that are known to be involved in both conditions²⁰, and very probably inducing type I interferon, whose expression in the skin is one of the highest among all organs involved in idiopathic LE^{15,16}.

In some individuals, photosensitive drugs such as hydrochlorothiazide, terbinafine, and etanercept can trigger cutaneous LE in photoexposed areas⁷, particularly in patients who had already LE serological markers before drug exposure²¹. Apart from keratinocyte necrosis/apoptosis, photosensitive drugs increase Ro/SSA expression on the surface of keratinocytes, as in idiopathic subacute CLE, with consequent increased production of anti-Ro/SSA antibodies and cytotoxicity against these keratinocytes that express the Ro antigen on their surface²².

Chemotherapeutic agents may induce CLE through cell apoptosis, with release of nucleosides that will act as target for autoantigens and Type I -IFN production¹².

Clinical manifestations of drug-induced LE

The time from starting the drug to the onset of lupus manifestations varies widely between drugs, but Di-LE usually occurs after months to years of exposure². In the case of oncologic therapy, symptoms can occur within days of exposure⁷. The latency period may also be shorter (days or weeks) when the drug is reintroduced²³.

Compared to the idiopathic SLE, Guicciardi et al. reported that patients with Di-SLE are considerably older and have more systemic manifestations, which are probably related to the advanced age and use of more medication²⁴. Manifestations may affect many organs as in idiopathic SLE, but organ involvement is relatively specific to the offending drug⁸.

Constitutional symptoms such as fever, weight loss, anorexia, and fatigue¹ and symptoms such as arthralgia/

arthritis, myalgia, and serositis are the most frequent¹³. Cutaneous manifestations are less frequent, contrasting with 70% of skin involvement in idiopathic SLE^{25,26}. An exception is cases induced by anti-TNF α drugs where the skin is involved in > 80% of cases². Occasionally, sicca syndrome and Raynaud's phenomenon can also be found².

Central nervous system, renal, gastrointestinal, and hematological manifestations are rare³ and also less frequent than in idiopathic SLE², except for neurological involvement for quinidine (up to 30%)²⁷ and lupus nephritis-like syndromes induced by hydralazine²⁸⁻³⁰, sulfasalazine, penicillamine, anti-TNF α , propylthiouracil, apixaban^{31,32}, and also to phytotherapeutic agents³³ and anti-neutrophil cytoplasmic antibodies (ANCA) vasculitis associated with hydralazine³⁰.

Di-CLE

Skin lesions in Di-CLE may present in an unspecified form or with the pattern of subacute or chronic CLE². Subacute CLE is the most common, accounting for 70-80% of cases⁷ and occurs mostly in older women often associated with photosensitivity⁷.

Cutaneous features are very similar to the idiopathic subacute CLE²⁴: erythematous, annular, papulosquamous lesions that do not usually evolve to scarring⁷ (Figs. 1 and 2), mainly on photoexposed areas, or occasionally in more protected areas³⁴. An atypical and more widespread lesion distribution³⁵, concomitant bullous and target lesions, vasculitis/purpura²², and erythema nodosum²⁶ should raise the suspicion of a drug-induced case, as well as a change in the phenotype of the disease⁵.

Chronic CLE is very rarely drug-induced⁷, corresponding to the least frequent subtype of Di-LE³⁴. It occurs mostly in women, around the age of 40 years³⁶, more often associated with 5-fluorouracil or anti-TNF α ⁷, tends to have a slower onset (months to years) and resolves over months³⁴. Lesions tend to occur more in photoexposed areas³⁴ and are clinically similar to the idiopathic form⁷ (Fig. 3).

Drug-induced lupus *tumidus* and *chilblain lupus* have also been described².

Histological characteristics

Differences between the histology of the idiopathic form of CLE and the drug-induced form have already been suggested, but studies are not concordant. Both forms are associated with focal vacuolization of the



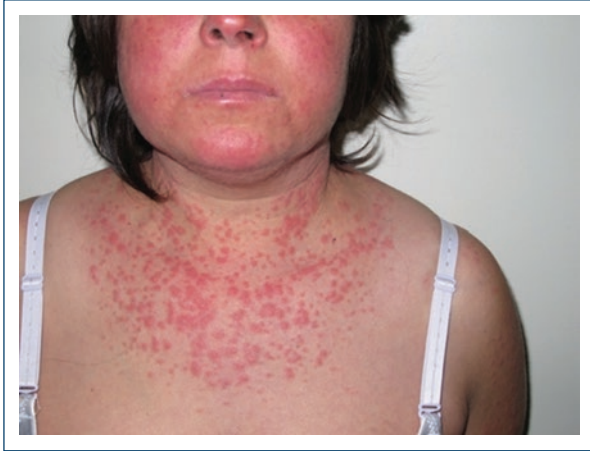

Figure 1. Subacute cutaneous lupus erythematosus induced by isoniazid.



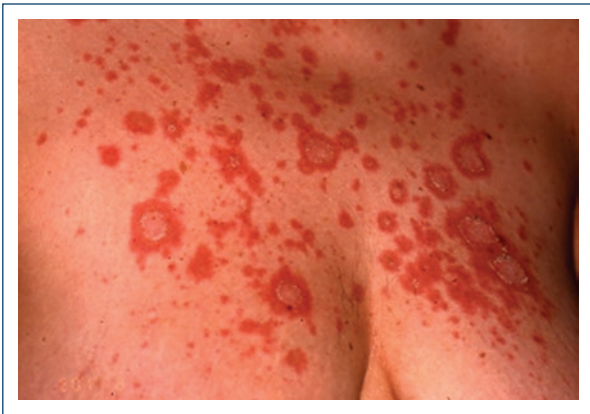

Figure 2. Subacute cutaneous lupus erythematosus induced by terbinafine in a patient with previous history of anti-Ro antibodies.

epidermal basal layer, perivascular and periadnexal lymphocytic infiltrates in the dermis, epidermal atrophy and edema, apoptotic keratinocytes and/or follicular obstruction²², and both can show granular IgM, IgG and C3 deposits at the dermoepidermal junction²².

Guicciardi et al. showed that subacute Di-CLE has no significant difference in the average number of eosinophils, basal layer cell liquefaction, keratinocyte necrosis, and depth and pattern of the inflammatory infiltrate but has less mucin deposition, more leukocytoclastic vasculitis, and IgM and C3 deposits in the basement membrane zone are less frequent²⁴, but for Hillesheim et al., mucin deposition is similar in both forms³⁷.



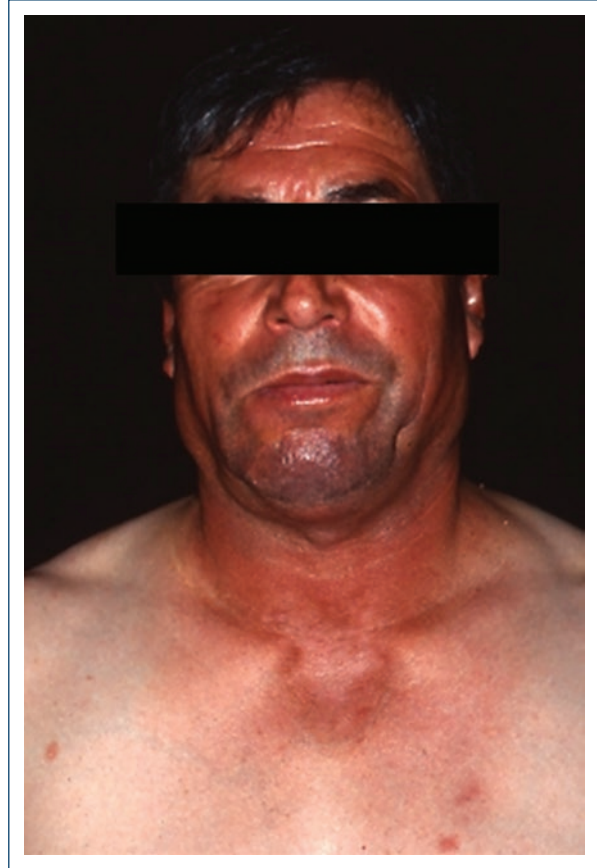

Figure 3. Hydrochlorothiazide-induced chronic cutaneous lupus erythematosus.

Laboratory findings

In Di-SLE erythrocyte, the sedimentation rate is high in up to 80% of patients⁸ whereas C-reactive protein tends to be normal, with the exception of quinidine-induced LE (high in 89% of cases)⁸. Anemia, leukopenia or thrombocytopenia are seldom found in Di-LE^{1,2}, except for thrombocytopenia reported in 47% of quinidine-induced LE⁸ and pancytopenia frequently associated with hydralazine³⁸. Coombs test is positive in < 30% and low complement levels are rare¹, except in some quinidine-induced forms (low C3 and/or C4 in up to 1/3 of cases)².

Autoantibodies to histone subunits, anti-histone antibodies (AHAs) are present in up to 95% of Di-SLE cases¹⁰ and are the hallmark and a very characteristic immunological marker of this form of Di-LE¹, particularly anti-H2A-H2B antibodies in contrast to anti-H3 and H4 histone subunits more frequent in the idiopathic forms². However, this differentiation is not commonly performed and also does not seem to add much

diagnostic value³⁹. AHAs can be IgG or IgM, although IgG is more prevalent in Di-LE³⁸. Still, their pattern depends on the culprit drug, with procainamide associated with both IgG and IgM and hydralazine and chlorpromazine predominantly IgM³⁸. Nevertheless, as AHAs are also present in > 50% of classic SLE, they cannot be used to distinguish drug-induced from idiopathic forms⁷. Furthermore, AHAs are not frequent in the cutaneous forms, and their presence is not synonymous with disease as they develop in 25% of patients treated with isoniazid, but only 1% of these develop clinical manifestations³⁹.

Antinuclear antibodies (ANAs) are frequent²; however, negative ANAs should not exclude the diagnosis, especially if the patient has other LE-associated autoantibodies²³. Anti-double-stranded deoxyribonucleic acid (anti-dsDNA) antibodies have been identified, mainly in those induced by anti-TNF α agents¹. Anti-Smith (anti-Sm) antibodies are found in < 5% of Di-LE cases¹, but have recently been described in six cases of Di-SLE^{1,32,40-43}, one case of subacute Di-CLE⁴⁴, and one of chronic Di-CLE³⁶. Anti-phospholipid antibodies, such as lupus anticoagulant, have been found in a few cases¹³, but, in these cases, the drug may just be unmasking idiopathic SLE as in the case published by Sieiro Santos et al.⁴⁵. Anti-cardiolipin antibody has also been reported in association with hydralazine, procainamide and minocycline⁸, metimazole^{10,32,45}, apixaban^{10,32,45}, and infliximab^{10,32,45}.

ANCA, both anti-proteinase-3 and anti-myeloperoxidase antibodies, have been identified in patients with minocycline and propylthiouracil-induced LE², especially in patients with renal and pulmonary vasculitis^{14,30,46}.

Anti-SSA/Ro (> 90%) and less frequently anti-SSB/La (< 50%) are similarly present in drug-induced and subacute CLE⁷, along with positive ANAs in 60-80% of cases⁴⁷ by seldom AHAs⁴⁸.

High autoantibody titers may persist for months to years after discontinuation of the offending drug, as opposed to clinical manifestations¹.

Diagnosis of Di-LE

Although this entity has been gaining relevance over the years, there is still no consensus about diagnostic criteria⁷ and a temporal link with clinical, pathological, and serological findings compatible with LE contributes to establishing the diagnosis⁴⁹. Borchers et al.⁸ have proposed the following criteria both for Di-SLE and Di-CLE: - continuous and sufficient exposure to a specific drug, - presence of at least one symptom consistent with

LE, - no history of disease before starting treatment, - temporal relationship between the start of the drug and onset of the manifestations, and - discontinuation of the drug and the disappearance of the manifestations¹. However, this definition still has some flaws, because there are reports of cases that persist despite drug discontinuation⁷ and cases of Di-LE in patients with a previous history of SLE⁵. Reappearance of drug reintroducing would contribute to the diagnosis, but this is not recommended³⁹.

Diagnosing Di-LE can be more difficult for larger latency periods, simultaneous introduction of several drugs, new therapies with little information about their long-term effects⁴, and for treatment of neoplastic or autoimmune diseases, as these underlying conditions may be confounding factors⁴⁹. In cases with several potentially suspected drugs, a probability algorithm such as Naranjo's can be used to guide which drug should be stopped first⁷.

Drugs frequently implicated in Di-LE

Over the years, an increasing number of drugs have been associated with Di-LE², particularly in recent years both due to new therapies used in oncology and autoimmune diseases² and due to new associations of "old" drugs⁷ (Table 1).

Drugs can be classified as high or low risk¹ or as high, medium, low, and very low risk of inducing SLE² (Table 2) or into definitely (isoniazid, procainamide, and hydralazine), probably (phenytoin and carbamazepine), possibly (lithium and lamotrigine) and recently reported to induce Di-LE^{4,50}. However, for instance, proton-pump inhibitors (PPIs) and terbinafine⁵¹ are not categorized.

Anti-TNF α -induced LE

LE induced by tumor necrosis factor-alpha inhibitors (anti-TNF α) is rare (< 1%), it affects mostly women^{45,52}, and in many cases, the drug just reveals a pre-existing LE². It is considered distinct, as it sets up several exceptions to the typical features of Di-LE, but the three main forms of LE have been described³⁶.

This seems to be a class effect but is particularly evident for infliximab⁴⁵ and etanercept⁵³. These drugs induce: - apoptosis enhancing formation of autoantibodies against nuclear antigens⁸; - negative regulation on C-reactive protein and TNF α with consequent decrease in the expression of the adhesion molecule CD44 and reduced clearance of apoptotic material⁸; - and increase in type I interferon levels, which influences plasma cell differentiation⁵¹ - "cytokine shift" with suppression of

Table 1. List of drugs more commonly associated with cutaneous lupus erythematosus, divided by subacute, chronic, and other types of CLE

Subacute cutaneous LE	Diuretics, hydrochlorothiazide ⁷ Diltiazem ² , amlodipine ³⁵ ACE inhibitors ⁴ , beta-blockers ⁷ , phenytoin, carbamazepine, lansoprazole, omeprazole, esomeprazole Anticholinergic agents: tiotropium ⁷ Terbinafine, antiretroviral therapy ⁴ Anti-TNF α , anti-IL17, anti-IL12/23 ⁷ Anti-PD1 (nivolumab, pembrolizumab)/anti-PDL1 (atezolizumab), anti-CTLA4 (ipilimumab) ⁷ , Immunoglobulins G, leflunomide ⁷ Mast cell inhibitors (mastinib), anti-CDK (palbociclib) ⁵¹ Allopurinol, mitotane, pirfenidone ⁴ Bupropion, ticlopidine, rosuvastatin, estroprogestatives ⁷ Paclitaxel, tamoxifen ⁵¹ , doxorubicin, docetaxel, gencitabine ⁷ , taxanes, pemetrexed, hydroxyurea ³⁴ , 5-FU compounds ⁶² , pazopanib, bevacizumab ²¹ Topical treatments: terbinafine, imiquimod cream ⁷ , topical beta-blocker ⁶³
Chronic cutaneous LE	Fluorouracil compounds ² , capecitabine, tegafur, and uracil/tegafur ⁶⁴ Non-steroidal anti-inflammatory drugs ⁷ , Anti-TNF α (infliximab, etanercept, adalimumab, certolizumab pegol and golimumab ⁷), Antifungals, intravenous immunoglobulin ⁶⁵
Other forms of cutaneous LE	<i>Lupus tumidus</i> : ustekinumab, bortezomide ⁵⁸ "Chilblain lupus": infliximab, adalimumab, etanercept ⁵⁸ Rowell syndrome: terbinafine ⁷

LE: lupus erythematosus.

T-helper 1 and increase of T-helper 2 cells, with B-cell activation and autoantibody formation^{45,54}.

In TNF α -induced-LE cutaneous (Fig. 4), renal, cerebral, and hematological involvement is most commonly seen^{45,52} as well as other atypical manifestations such as hepatitis, pneumonitis, valvulitis, deep vein thrombosis, neuritis, and myositis have also been reported⁵².

ANAs and anti-dsDNA are very common (90% of cases)⁵⁵ as well as anti-cardiolipin antibodies (25% of cases),⁴⁵ but anti-histone antibodies are usually negative². Anti-dsDNA antibodies are predominantly IgM with less systemic pathogenicity than the IgG antibodies found in idiopathic SLE, and therefore, this anti-TNF α -induced LE is less severe⁵³. These autoantibodies are often present without clinically evident disease². Hypocomplementemia is relatively frequent².

In milder cases, patients can tolerate substitution to another anti-TNF α ^{25,54}, and some might tolerate treatment continuation, eventually adding immunosuppressive drugs⁴⁵.

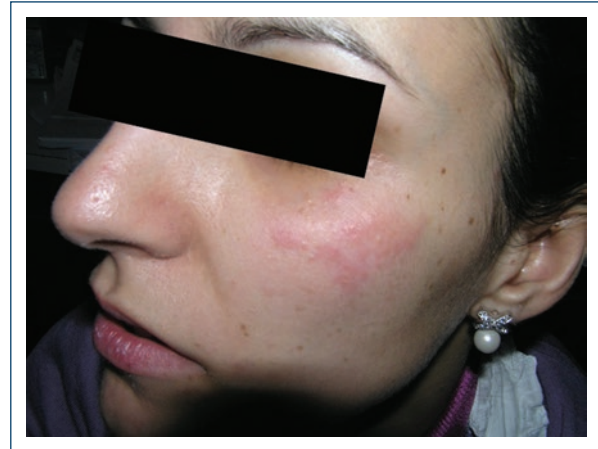

**Figure 4.** Drug-induced SLE: erythematous asymptomatic lesions on malar areas in a patient who developed ANA after use of anti-TNF- α for Crohn's disease.

COVID-19 vaccine-induced LE

Given the need for rapid development of SARS-CoV-2 vaccines in response to the COVID-19 pandemic, there has not been sufficient time for studies about their adverse effects in the population and, recently, reports of vaccine-associated outbreaks of autoimmune diseases and vaccine-induced cases of LE have been reported⁴², as with previous vaccinations^{43,56}. Nevertheless, these effects should not discredit vaccination⁵⁶.

Patients with autoimmune diseases already have, *ad initium*, a higher propensity to develop complications from the vaccine. It has been reported that 1/3 of patients with idiopathic LE who received SARS-CoV-2 vaccination had an outbreak of their underlying autoimmune disease⁴³. Still, in addition to disease exacerbations, Sagy et al. reported the case of three patients with SLE onset after vaccination with the Pfizer BNT162b2 mRNA vaccine, two of whom developed cutaneous manifestations⁴³. Khanna et al. reported a case of SLE induced by the Pfizer BNT162b2 mRNA vaccine and reviewed eight other cases induced by the Pfizer, the Astra-Zeneca, and Moderna mRNA vaccines⁴². Most patients were female between 30 and 40 years old, and lupus involved the skin and the musculoskeletal system, followed by the renal and gastrointestinal systems⁴².

Possible mechanisms included molecular mimicry and the activation of toll-like receptors (TLRs) on antigen-presenting cells with production of specific autoantibodies⁴³ or activation of TLRs by the viral mRNA, in conjunction with cytosolic inflammatory components, namely, the pyrin domain of the NLR family (NLRP3), leading to the onset of inflammation and autoimmunity⁵⁶.

Table 2. Drugs associated with systemic lupus erythematosus, with organization according to the risk of inducing the systemic type

Very low risk	Statins, anti-TNF α ² Minocycline ⁴
Low risk	Carbamazepine, phenytoin, primidone, ethosuximide ¹ Penicillamine, methyl dopa, sulfasalazine, minocycline, isoniazid, chlorpromazine, propylthiouracil ² Captopril, acebutolol ²⁶
Intermediate risk	Quinidine ² Isoniazid ⁴
High risk	Procainamide (20-30%) ⁴ Hydralazine (5-10%) ⁴

Reversibility and treatment of Di-LE

Clinical manifestations of Di-LE tend to resolve after drug discontinuation, the first recommended therapeutic step (2) that should be associated with lifestyle modifications such as smoking cessation and sun protection⁵¹.

If a lupus-like condition persists after drug withdrawal, treatment should be based on patient's manifestations², but this treatment can often be reduced or even discontinued as symptoms resolve⁵¹.

In skin lesions, topical agents, such as corticosteroids or calcineurin inhibitors, are recommended² or, when lesions are more generalized, systemic therapies such as anti-malarials, non-steroidal anti-inflammatory drugs (NSAIDs), and corticosteroids may be used². Systemic immunosuppressants such as azathioprine, cyclophosphamide, mycophenolate mofetil², or biologic therapeutics³ may be needed, particularly in Di-SLE with involvement of multiple organs and systems⁷.

Reintroduction of the culprit drug may be safe and effective in some cases with minor symptoms, but it is suggested that reintroduction should be associated with a short-term immunosuppressive treatment⁵⁷. Maintenance of treatment with the causative drug has been described in patients under therapy with some anti-TNF α (infliximab and adalimumab), in most cases associated with systemic immunosuppressive agents⁵⁸. This approach can be very useful, especially in patients with chemotherapy-induced LE³⁴.

For some therapeutic classes, such as PPIs, thiazide diuretics, anti-TNF α , and chemotherapy agents, class effects have been reported⁵⁹; thus, it may be necessary to contraindicate drugs of the same drug class⁷. There are also case reports of the disease recurrence after

switching pharmacological classes, which reinforces the idea that there may be some genetic susceptibility for Di-LE⁶⁰.

Resolution of clinical manifestations depends on several factors such as the type of drug, the type of clinical manifestations and their severity, and the characteristics of the patients, including their underlying disease². Serological findings take longer resolution⁶¹, so they should not be used for therapy adjustment and evaluation². When the manifestations are not reversible, it might mean that the condition originated from a pre-existing LE that was unmasked by a drug recently added to the patient's medication².

Regular follow-up after resolution and in regards to the suspicion of a possible genetic susceptibility for the development of autoimmunity is recommended¹³.

Conclusion

Di-LE is indeed gaining importance in current clinical practice and, consequently, the number of studies published on this topic has been increasing, as well as the knowledge about the disease and main culprit drugs. However, most publications are isolated clinical case reports, with few studies adding new information on more precise diagnostic criteria and better knowledge of pathophysiology, characteristics of the implicated drugs, and their risk factors. This might allow, in the future, to screen patients more likely to develop the disease and avoid higher-risk drugs in more susceptible patients. In addition, a greater understanding of Di-LE may also contribute to explain pathomechanisms involved in the idiopathic forms and help develop more targeted treatments.

Funding

None.

Conflicts of interest

None.

Ethical disclosures

Protection of human and animal subjects. The authors declare that no experiments were performed on humans or animals for this study.

Confidentiality of data. The authors declare that they have followed the protocols of their work center on the publication of patient data.

Right to privacy and informed consent. The authors have obtained the written informed consent of the patients or subjects mentioned in the article. The corresponding author is in possession of this document.

Use of artificial intelligence for generating text. The authors declare that they have not used any type of generative artificial intelligence for the writing of this manuscript nor for the creation of images, graphics, tables, or their corresponding captions.

References

- Aly R, Zeng X, Upadhyay K. Drug-induced lupus secondary to ethosuximide in association with acute tubulointerstitial nephritis and nephrotic syndrome. *Pediatr Rep.* 2022;14:190-9.
- Vaglio A, Grayson PC, Fenaroli P, Gianfreda D, Boccaletti V, Giggeri GM, et al. Drug-induced lupus: traditional and new concepts. *Autoimmun Rev.* 2018;17:912-8.
- Hindosh N, Kotala R, Probasco L, Bal S. Terbinafine induced lupus erythematosus with progression to lupus nephritis. *Cureus.* 2022;14:e23887.
- He Y, Sawalha AH. Drug-induced lupus erythematosus: an update on drugs and mechanisms. *Curr Opin Rheumatol.* 2018;30:490-7.
- Keyes E, Grinnell M, Vazquez T, Diaz D, Thomas P, Werth VP. Drug-induced subacute cutaneous lupus erythematosus in previously diagnosed systemic lupus erythematosus patients: a case series. *JAAD Case Rep.* 2021;12:18-21.
- Zamora EF, Callen JP, Schadt CR. Drug-induced subacute cutaneous lupus erythematosus associated with abatacept. *Lupus.* 2021;30:661-3.
- Bataille P, Chasset F, Monfort JB, De Risi-Pugliese T, Soria A, Francès C, et al. Cutaneous drug-induced lupus erythematosus: clinical and immunological characteristics and update on new associated drugs. *Ann Dermatol Venereol.* 2021;148:211-20.
- Borchers AT, Keen CL, Gershwin ME. Drug-induced lupus. *Ann N Y Acad Sci.* 2007;1108:166-82.
- Papadopoulou E, Saroglou M, Ismailos G, Fletsios D, Tsalvis D, Tryfon S. Pearls for the diagnosis and possible pathophysiological mechanisms of valproic acid-induced lupus erythematosus: a literature review. *Lupus.* 2022;31:650-8.
- Beernaert L, Vanderhulst J. Antithyroid drug-induced lupus erythematosus and immunoglobulin A deficiency. *Am J Case Rep.* 2020;21:e927929.
- Pérez-De-Lis M, Retamozo S, Flores-Chávez A, Kostov B, Pérez-Alvarez R, Brito-Zerón P, et al. Autoimmune diseases induced by biological agents. A review of 12,731 cases (BIOGEAS Registry). *Expert Opin Drug Saf.* 2017;16:1255-71.
- Cornacchia MA, Coromilas AJ, Gallitano SM, Frank RC, Halasz CL. Subacute cutaneous lupus erythematosus induced by gemcitabine in 2 patients with pancreatic cancer. *JAAD Case Rep.* 2019;5:596-601.
- Kirakossian D, Ghosh P. Drug-induced lupus, a one-time hit or a harbinger of future autoimmunity: a case report. *Perm J.* 2020;24:19.121.
- Espinosa MC, Ding B, Choi K, Cohen DN, Marcelli M, Hfoeze OW. A simultaneous presentation of drug-induced lupus with drug-induced ANCA vasculitis secondary to hydralazine use in a patient with sarcoidosis. *Proc (Bayl Univ Med Cent).* 2019;32:231-4.
- Ramaswamy M, Tummala R, Streicher K, da Costa AN, Brohawn PZ. The pathogenesis, molecular mechanisms, and therapeutic potential of the interferon pathway in systemic lupus erythematosus and other autoimmune diseases. *Int J Mol Sci.* 2021;22:11286.
- Merola JF, Wang W, Wager CG, Hamann S, Zhang X, Thai A, et al. RNA tape sampling in cutaneous lupus erythematosus discriminates affected from unaffected and healthy volunteer skin. *Lupus Sci Med.* 2021;8:e000428.
- Buchanan S, Rosemergy I, Healy P. Drug-induced subacute cutaneous lupus erythematosus due to treatment with interferon beta-1a. *N Z Med J.* 2013;126:98-101.
- Araujo-Fernandez S, Ahijon-Lana M, Isenberg DA. Drug-induced lupus: including anti-tumour necrosis factor and interferon induced. *Lupus.* 2014;23:545-53.
- Sladkova V, Mares J, Lubenova B, Hlustik P, Kanovsky P. Drug-induced systemic lupus erythematosus in interferon beta-1b therapy. *Neuro Endocrinol Lett.* 2011;32:4-6.
- Petty AJ, Floyd L, Henderson C, Nicholas MW. Cutaneous lupus erythematosus: progress and challenges. *Curr Allergy Asthma Rep.* 2020;20:12.
- Russell-Goldman E, Nazarian RM. Subacute cutaneous lupus erythematosus with positive anti-Ro antibodies following palbociclib and letrozole treatment: a case report and literature review. *J Cutan Pathol.* 2020;47:654-8.
- Gray T, Segars K, Farsi M, Ross R, Miller R. Drug-induced anti-Ro positive subacute cutaneous lupus in a man treated with olmesartan. *Dermatol Online J.* 2019;25:13030/qt3xf8k540.
- Rahman MF, Panezai MA, Szerlip HM. Hydralazine-induced pericardial effusion. *Proc (Bayl Univ Med Cent).* 2019;32:377-8.
- Guicciardi F, Atzori L, Marzano AV, Tavecchio S, Girolomoni G, Colato C, et al. Are there distinct clinical and pathological features distinguishing idiopathic from drug-induced subacute cutaneous lupus erythematosus? A European retrospective multicenter study. *J Am Acad Dermatol.* 2019;81:403-11.
- Barber C, Song EJ. New-onset systemic lupus erythematosus in a patient receiving risankizumab for psoriasis. *JAAD Case Rep.* 2022;25:104-6.
- McNamara K, Hughes OB, Strowd LC. Cutaneous drug eruptions including serum sickness-like reaction, symmetrical drug-related intertriginous and flexural exanthema, and drug-induced lupus. *Clin Dermatol.* 2020;38:641-7.
- Tayer-Shifman OE, Bingham KS, Touma Z. Neuropsychiatric systemic lupus erythematosus in older adults: diagnosis and management. *Drugs Aging.* 2022;39:129-42.
- Baradhi KM. An intriguing case of anemia and renal failure. *Proc (Bayl Univ Med Cent).* 2019;32:78-9.
- Khan N, Reichel R, Khurshid A, Tso K, Broussard J, Dass A. Hydralazine-induced isolated lupus nephritis. *Ochsner J.* 2020;20:187-92.
- Padala SA, Medepalli VM, Mohammed A, Nahman S. Hydralazine-induced dual antineutrophil cytoplasmic antibody positive vasculitis and nephritis. *Cureus.* 2020;12:e8911.
- Pan X, Yuan Y, Huang F, Tian M. Severe lupus induced by the tumor necrosis factor-alpha inhibitor Anbainuo: a case report. *J Int Med Res.* 2021;49:3000605211022510.
- Rakita U, Grushchak S, Guo L, Braniecki M, Mehta S. Atypical subacute cutaneous lupus in a patient on apixaban anticoagulation therapy: a case report and review of the literature. *Cureus.* 2021;13:e16571.
- Rashid AM, Ghani FA, Mat LN, Lim CT. Herbal medication triggering lupus nephritis-a case report. *BMC Complement Med Ther.* 2020;20:163.
- Sibaud V. Anticancer treatments and photosensitivity. *J Eur Acad Dermatol Venereol.* 2022;36(Suppl 6):51-8.
- Mizuta T, Kato M. Amlodipine-induced subacute cutaneous lupus erythematosus localized to non-sun-exposed areas. *Case Rep Dermatol.* 2021;14:71-6.
- Brehon A, Moguelet P, Guégan S, Abisror N, Barbaud A, Beal C, et al. Discoid drug-induced lupus erythematosus induced by antitumor necrosis factor agents is a very rare subtype of cutaneous lupus: three cases and literature review. *Dermatol Ther.* 2020;33:e13364.
- Hillesheim PB, Bahrami S, Jeffy BG, Callen JP. Tissue eosinophilia: not an indicator of drug-induced subacute cutaneous lupus erythematosus. *Arch Dermatol.* 2012 Feb;148(2):190-3. doi: 10.1001/archdermatol.2011.290. Epub 2011 Oct 17.
- Brar Y, Yang NR, Poliyedath A. Hydralazine-induced lupus presenting with pancytopenia: a case report. *Cureus.* 2022;14:e29793.
- Lee AY. Clinical use of anti-histone antibodies in idiopathic and drug-induced lupus. *Immunol Med.* 2022;45:180-5.
- Cerqueira A, Seco T, Paiva D, Martins H, Cotter J. Isoniazid-induced lupus: when the cure can be lethal. *Cureus.* 2020;12:e7311.
- Selamet U, Hanna RM, Sisk A, Abdelnour L, Ghobry L, Kurtz I. Acute interstitial nephritis and drug-induced systemic lupus erythematosus due to chlorthalidone and amiodarone: a case report. *SAGE Open Med Case Rep.* 2020;8:2050313X20910029.
- Dempsey H, Aitchison G, Goble G, Snook R. Serologic presentation of lamotrigine-induced lupus. *Case Rep Neurol Med.* 2022;2022:8756308.
- Khanna U, Oprea Y, Mir A, Halverstam C. New diagnosis of systemic lupus erythematosus after COVID-19 vaccination: a case report and review of literature. *JAAD Case Rep.* 2022;30:30-4.
- Sagy I, Zeller L, Raviv Y, Porges T, Bieber A, Abu-Shakra M. New-onset systemic lupus erythematosus following BNT162b2 mRNA COVID-19 vaccine: a case series and literature review. *Rheumatol Int.* 2022;42:2261-6.
- Tarazi M, Aiempnakit K, Werth VP. Subacute cutaneous lupus erythematosus and systemic lupus erythematosus associated with abatacept. *JAAD Case Rep.* 2018;4:698-700.
- Santos CS, Castro CA, Morales CM, Álvarez ED. Anti-TNF- α -induced lupus syndrome: two case reports and review of current literature. *Z Rheumatol.* 2021;80:481-6.
- Rubin RL, Haluptzok RF, Davila LM. Severe hydralazine-induced lupus presenting as systemic lupus erythematosus. *Lupus.* 2020;29:509-13.
- Tierney E, Kirthi S, Ramsay B, Ahmad K. Ustekinumab-induced subacute cutaneous lupus. *JAAD Case Rep.* 2019;5:271-3.
- Di Bartolomeo L, Irrera N, Campo GM, Borgia F, Motolese A, Vaccaro F, et al. Drug-induced photosensitivity: clinical types of phototoxicity and photoallergy and pathogenetic mechanisms. *Front Allergy.* 2022;3:876695.
- Nogueira AR, Tabuas-Pereira M, Aragao A, Verissimo MT. A severe presentation of drug-induced lupus erythematosus. *J Med Cases.* 2019;10:246-8.

51. Jadhav P, Kulkarni T, Jadhav J, Desai S, Baviskar R. Levetiracetam-induced systemic lupus erythematosus. *J R Coll Physicians Edinb.* 2021;51:58-60.
52. Borucki R, Werth VP. Cutaneous lupus erythematosus induced by drugs-novel insights. *Expert Rev Clin Pharmacol.* 2020;13:35-42.
53. Shovman O, Tamar S, Amital H, Watad A, Shoenfeld Y. Diverse patterns of anti-TNF- α -induced lupus: case series and review of the literature. *Clin Rheumatol.* 2018;37:563-8.
54. Said JT, Elman SA, Merola JF. Evaluating safety and compatibility of anti-tumor necrosis factor therapy in patients with connective tissue disorders. *Ann Transl Med.* 2021;9:430.
55. Fonseca A, Sunny J, Felipez LM. Antitumor necrosis factor-alpha (TNF- α) infliximab-induced pleural effusion and pericarditis in crohn's disease. *Case Rep Pediatr.* 2021;2021:9989729.
56. Mantis J, Bhavsar R, Abrudescu A. Drug-induced lupus erythematosus associated with antiretroviral therapy in a patient with human immunodeficiency virus: a case report. *Cureus.* 2017;9:e1661.
56. Chen Y, Xu Z, Wang P, Li XM, Shuai ZW, Ye DQ, et al. New-onset autoimmune phenomena post-COVID-19 vaccination. *Immunology.* 2022;165:386-401.
57. Pathak S, Cherry S, Samad S, Aftab A. Successful clozapine rechallenge in a patient with suspected drug induced lupus. *BMJ Case Rep.* 2019;12:e228574.
58. Shabeeb N, Hinshaw M, Pei S, Craddock L, Keenan T, Endo J. Clinical features of tumor necrosis factor- α -inhibitor induced chilblain lupus: a case series. *JAAD Case Rep.* 2021;12:81-4.
59. Ferro A, Filoni A, Pavan A, Pasello G, Guarneri V, Conte P, et al. Subacute cutaneous lupus erythematosus-like eruption induced by EGFR-tyrosine kinase inhibitor in EGFR-mutated non-small cell lung cancer: a case report. *Front Med (Lausanne).* 2021;8:570921.
60. Yoshikawa N, Matsubara E, Yamamoto M, Yamazaki H, Uehara M, Kamata M, et al. Drug-induced bullous pemphigoid and lupus erythematosus occurring under anti-TNF- α and IL-6 therapy in a patient with rheumatoid arthritis. *Intern Med.* 2020;59:2611-8.
61. Safadi MG, Smith K, Hassan S, Patel V, Viglione M, Zahner SL. Probable drug-induced lupus erythematosus by zonisamide. *JAAD Case Rep.* 2021;17:4-6.
62. Shakhbazova A, Marsch AF. Systemic 5-fluorouracil induced lupus erythematosus: a review of the literature. *Dermatol Online J.* 2019;25:13030/qt3nw0p7hn.
63. Bilewicz-Stebel M, Miziolek B, Bergler-Czop B, Stańkowska A. Drug-induced subacute cutaneous lupus erythematosus caused by a topical beta blocker-timolol. *Acta Dermatovenerol Croat.* 2018;26:44-7.
64. Cohen PR. Discoid lupus erythematosus lesions associated with systemic fluorouracil agents: a case report and review. *Cureus.* 2020;12:e7828.
65. Jennings T, Ahmed S, Aphale A, Lee J, Valdes-Rodriguez R. Intravenous immunoglobulin G use in patients with chronic inflammatory demyelinating polyneuropathy: an uncommon cause of drug-induced discoid lupus erythematosus. *Australas J Dermatol.* 2019;60:e208-10.